

Radiology of GIT

Dr.P.Rajan MD DMRD DNB

Assistant Professor

Department of Radiodiagnosis

Medical College Calicut

Normal abd/kub



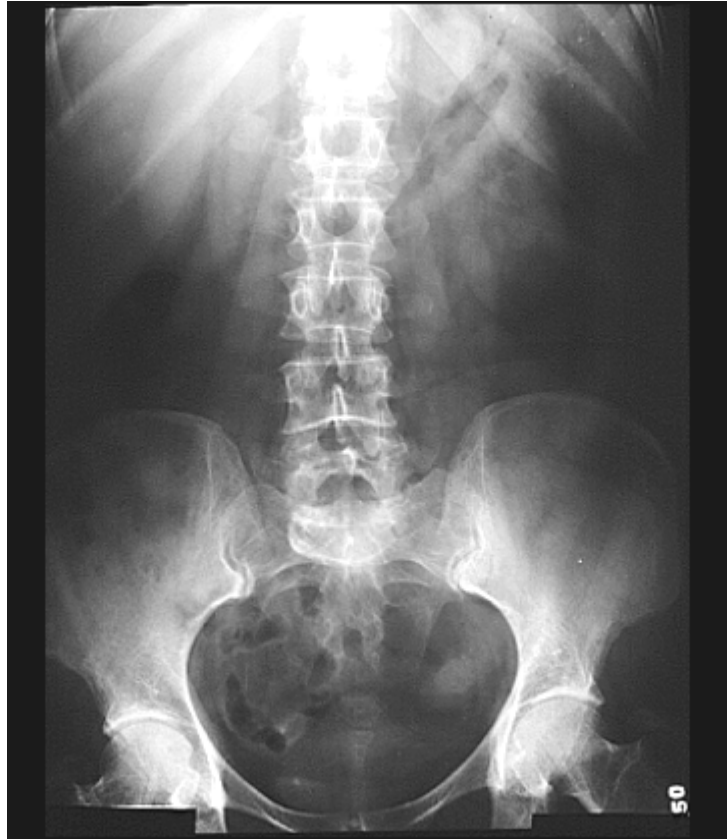

Normal



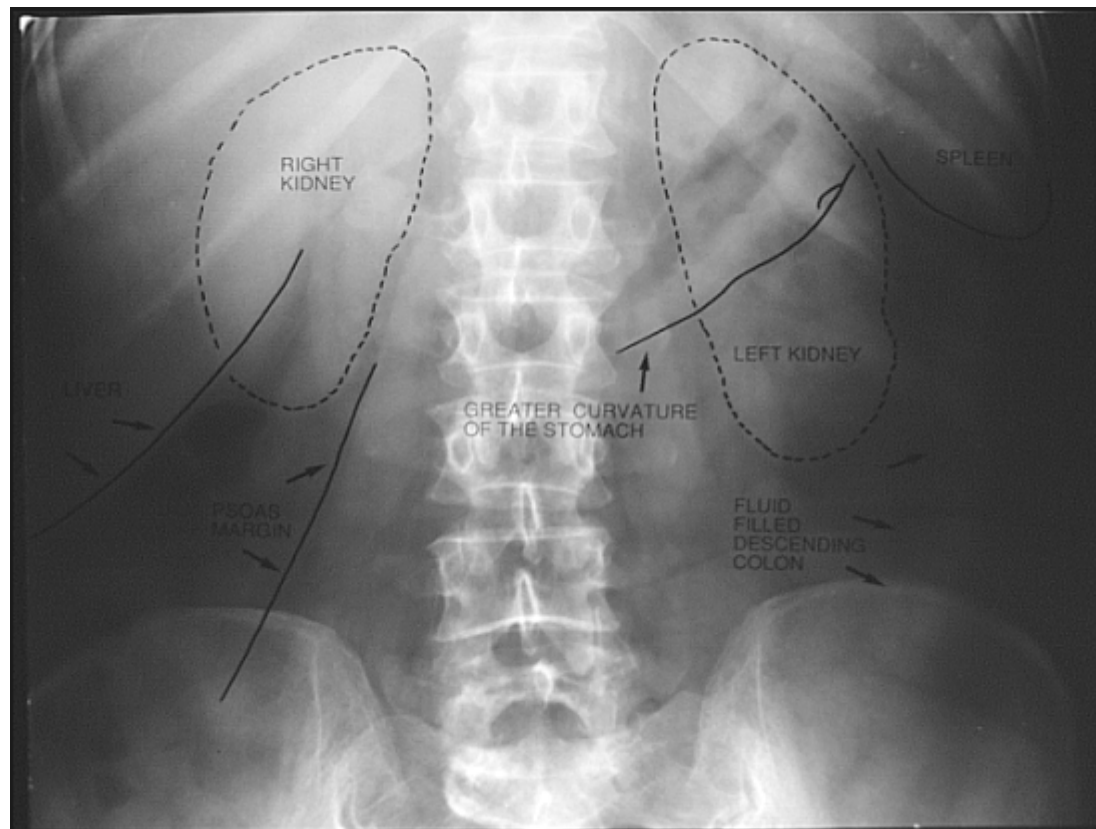

GB Stone

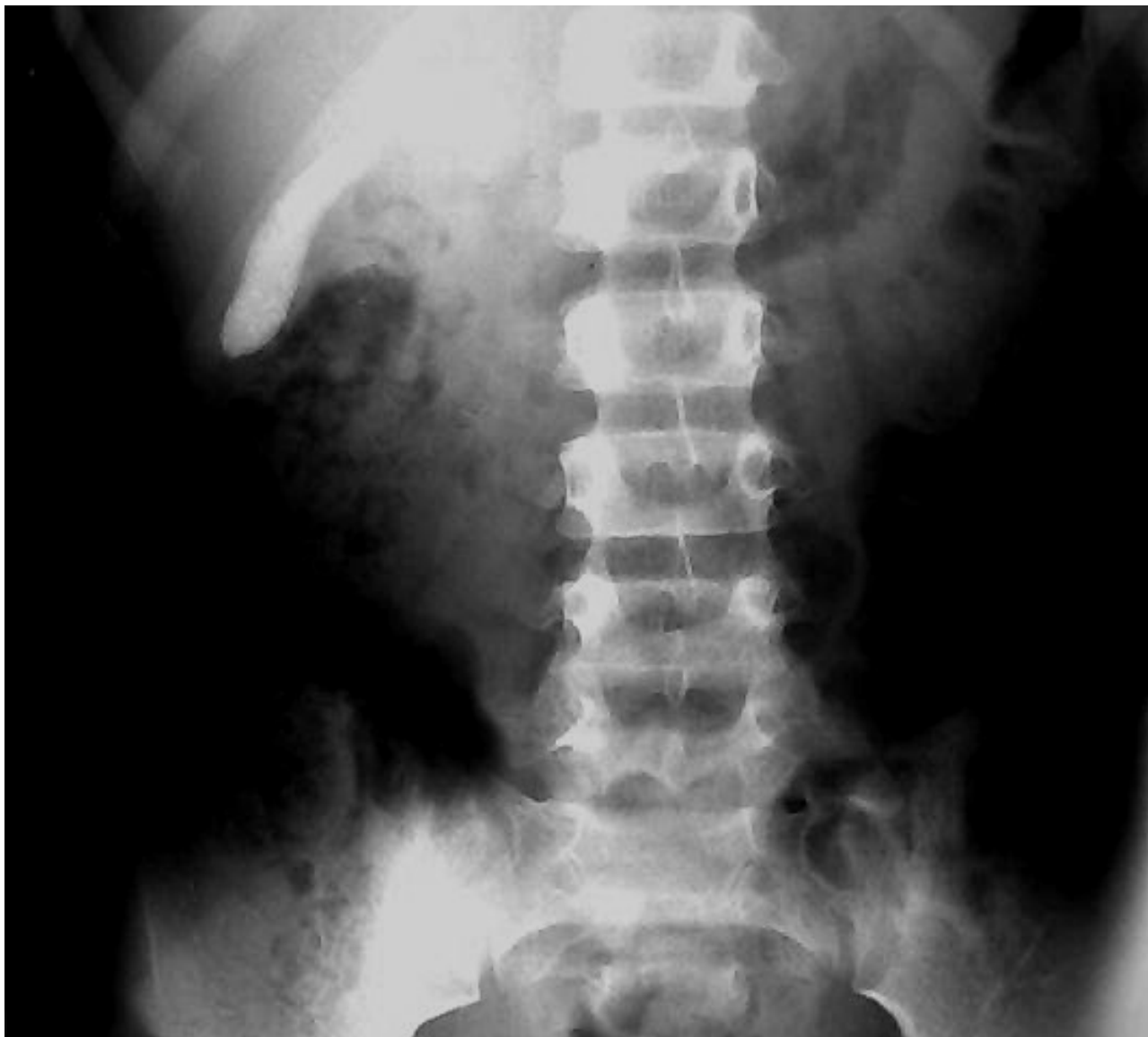

Pan.calcification

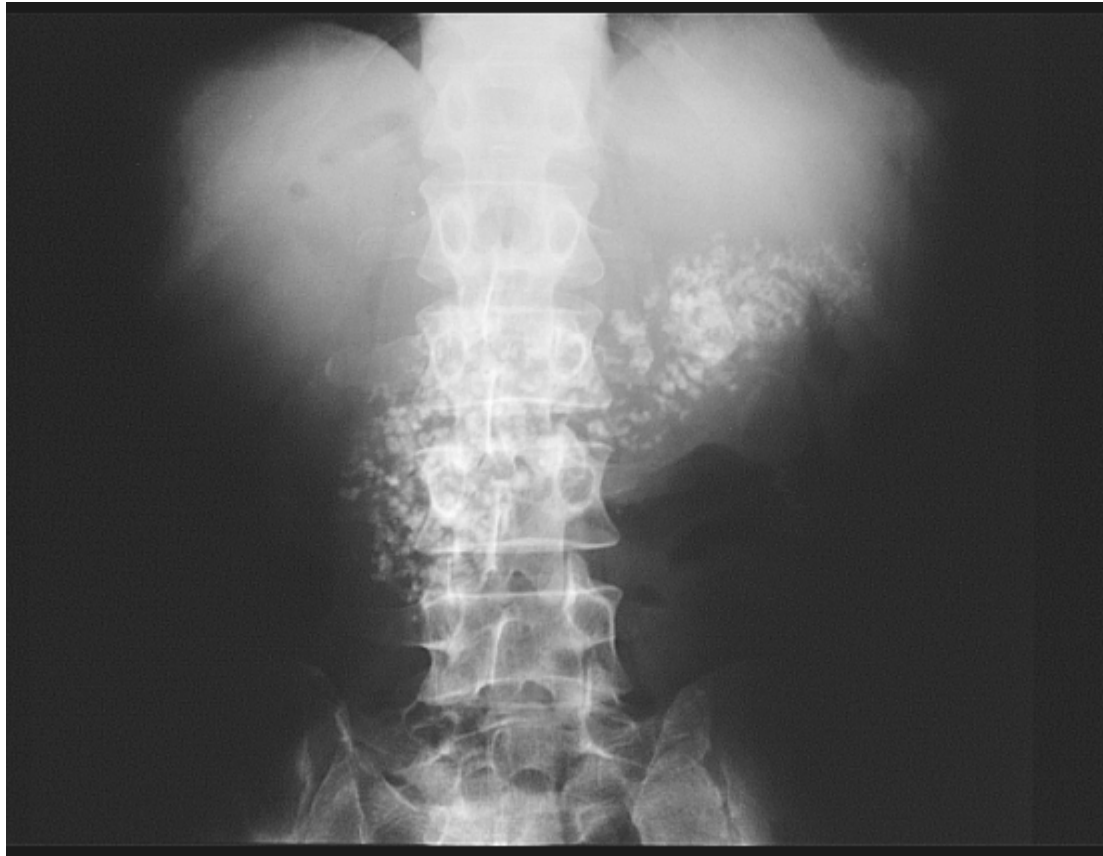

Fibroid calcification



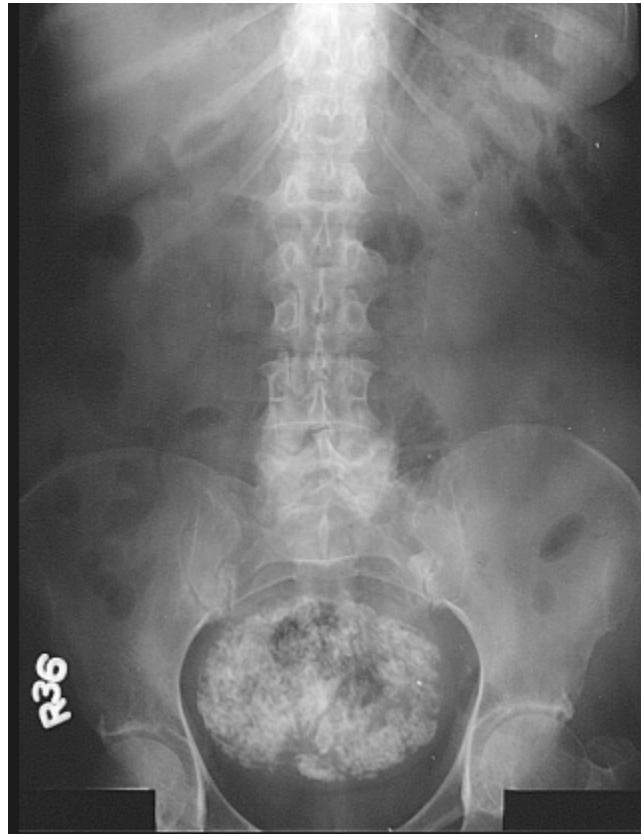

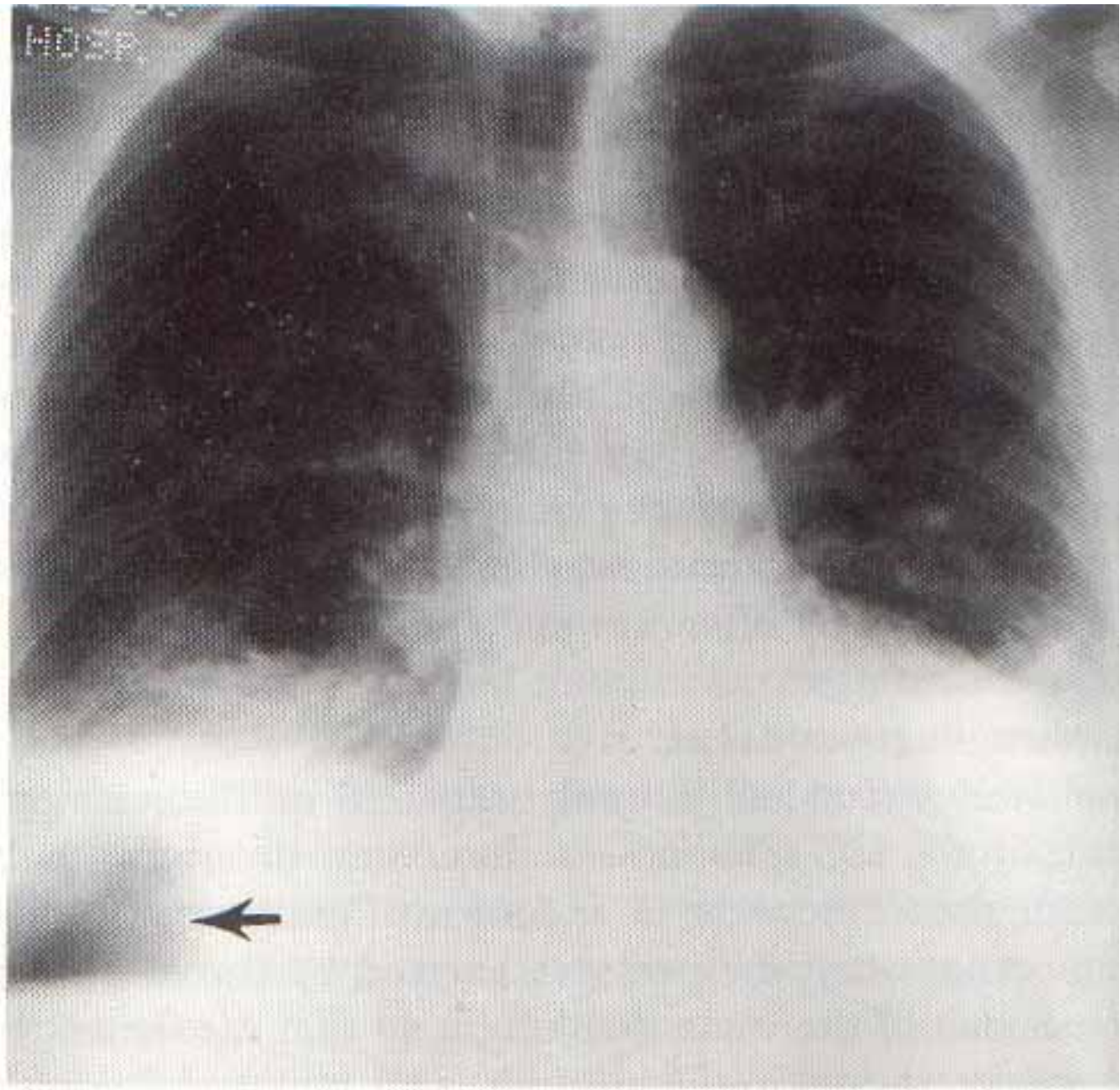

Pneumoperitoneum

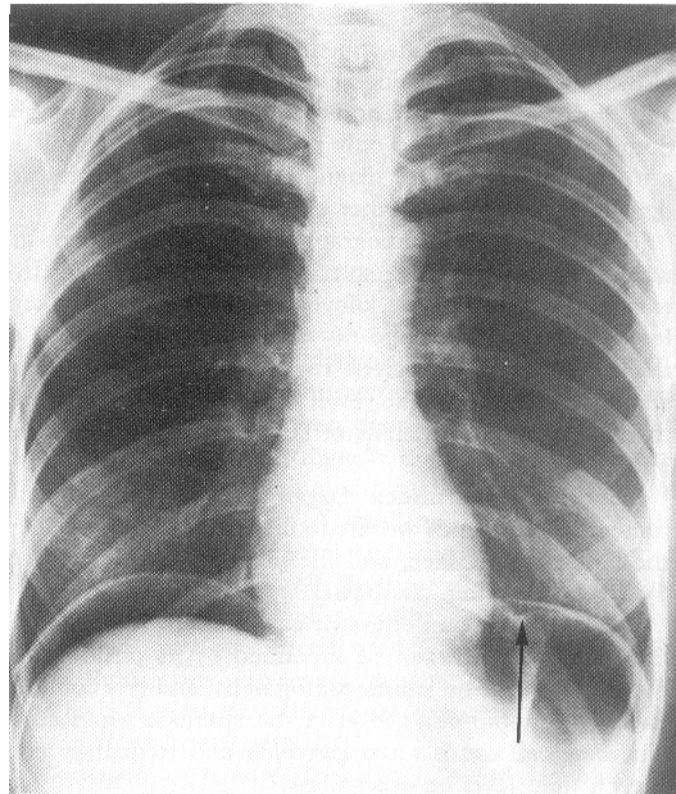

pneumoperitoneum





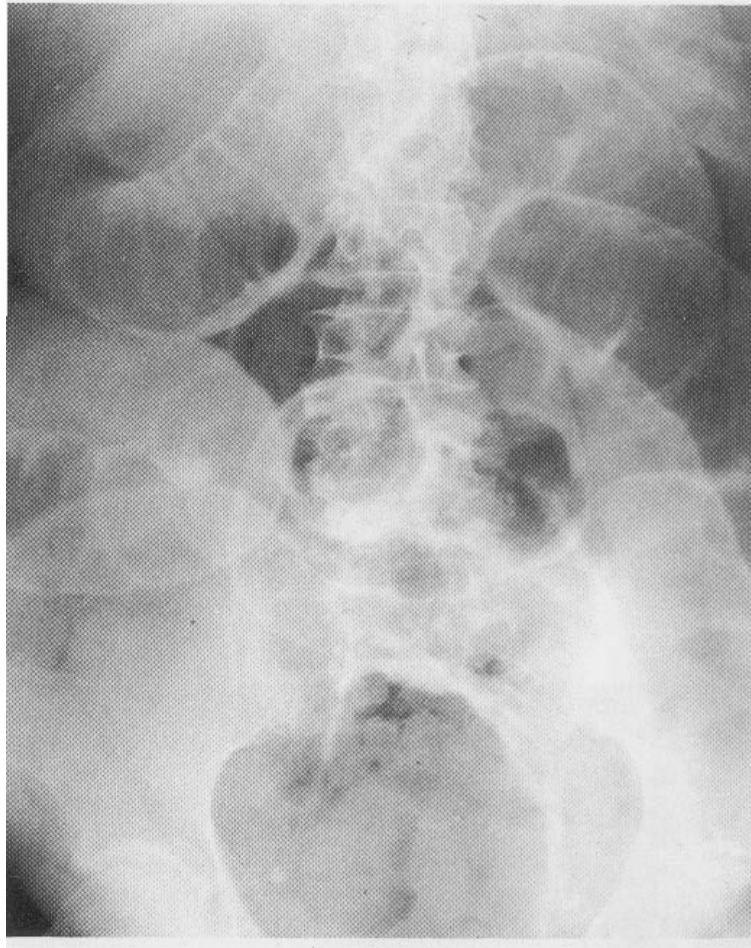

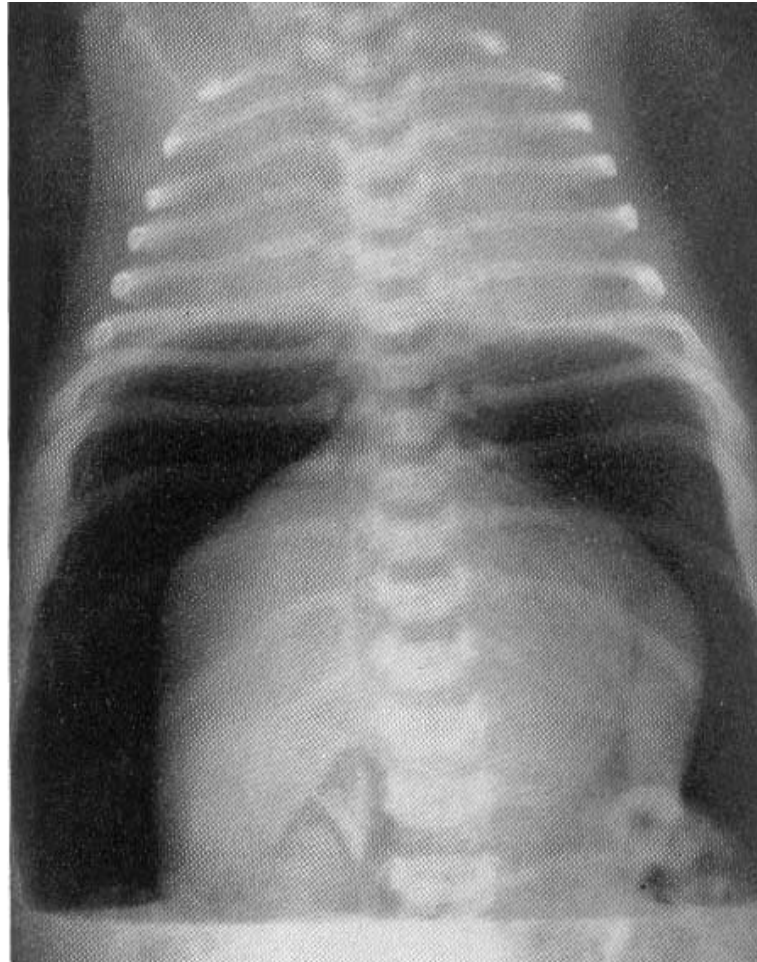

Achalasia

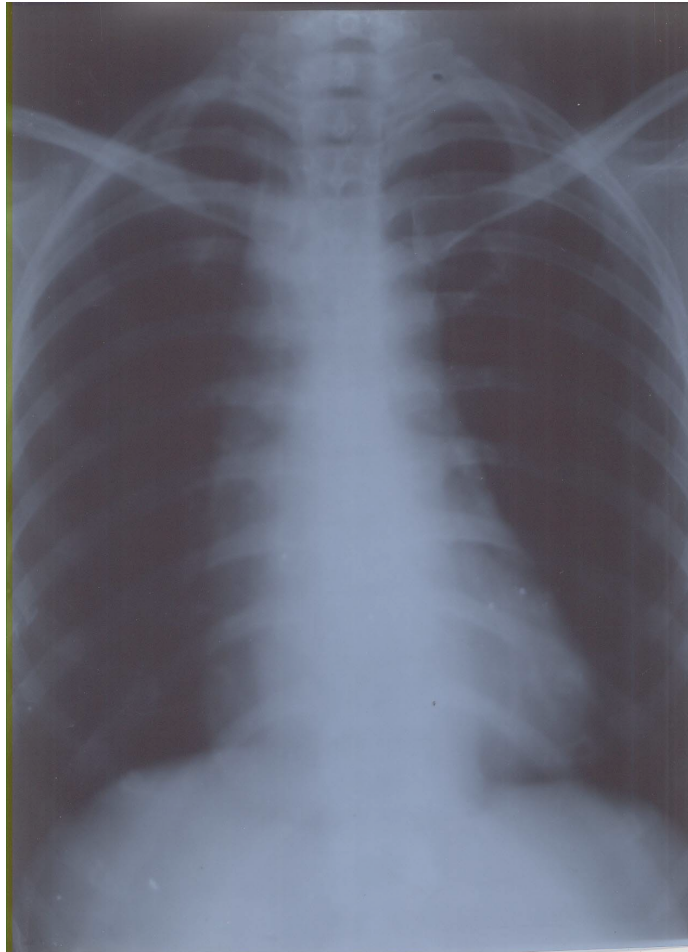

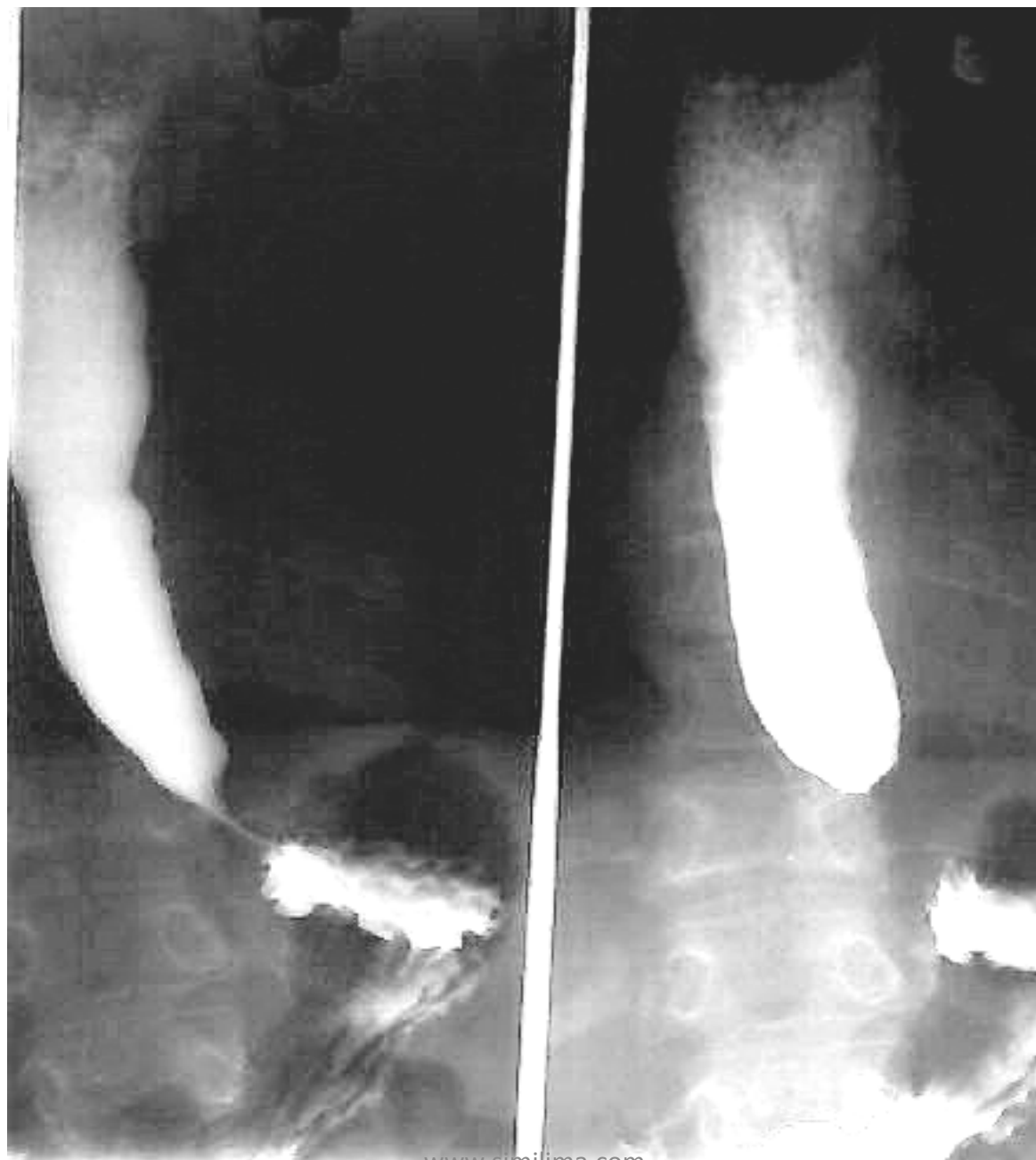

Oe. Varices



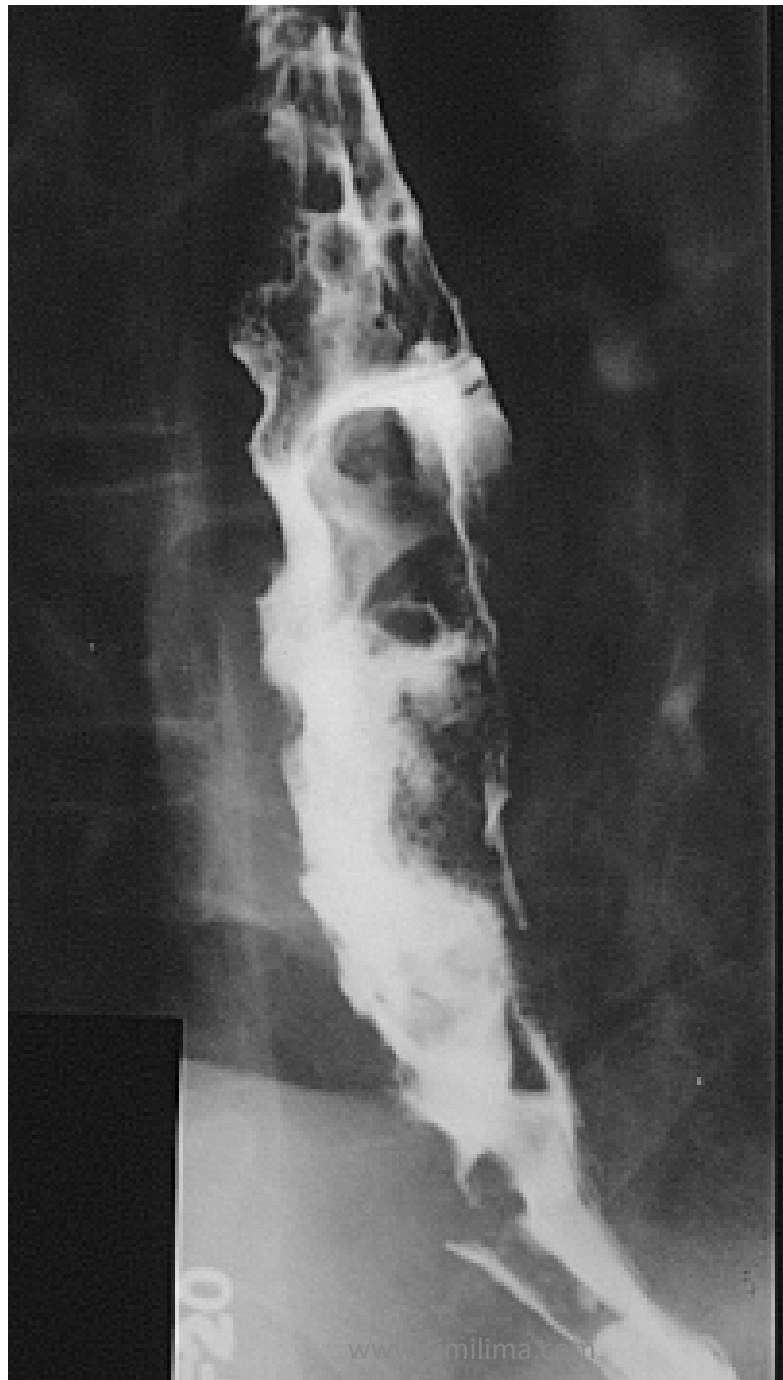

C.oesophagitis





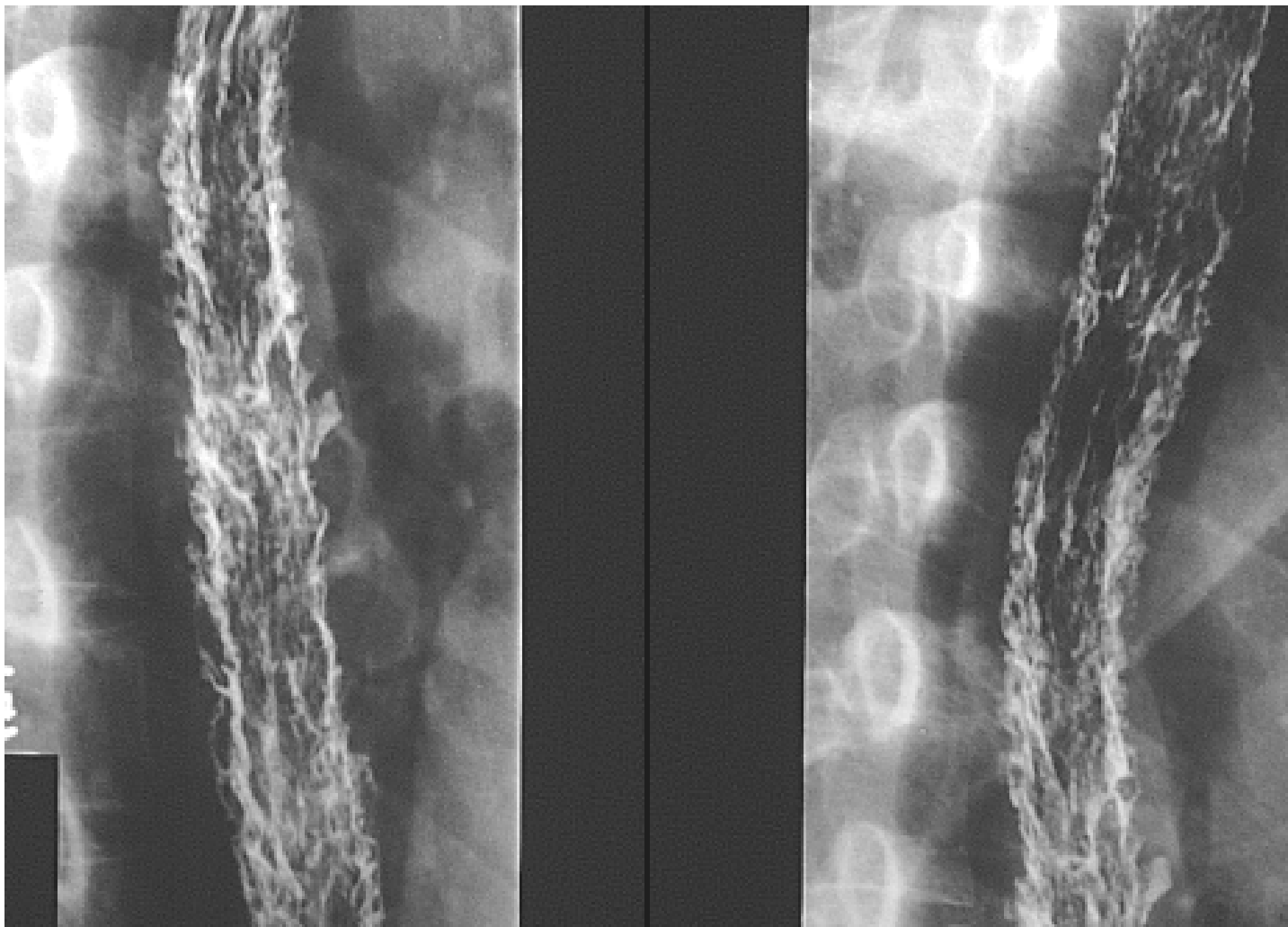

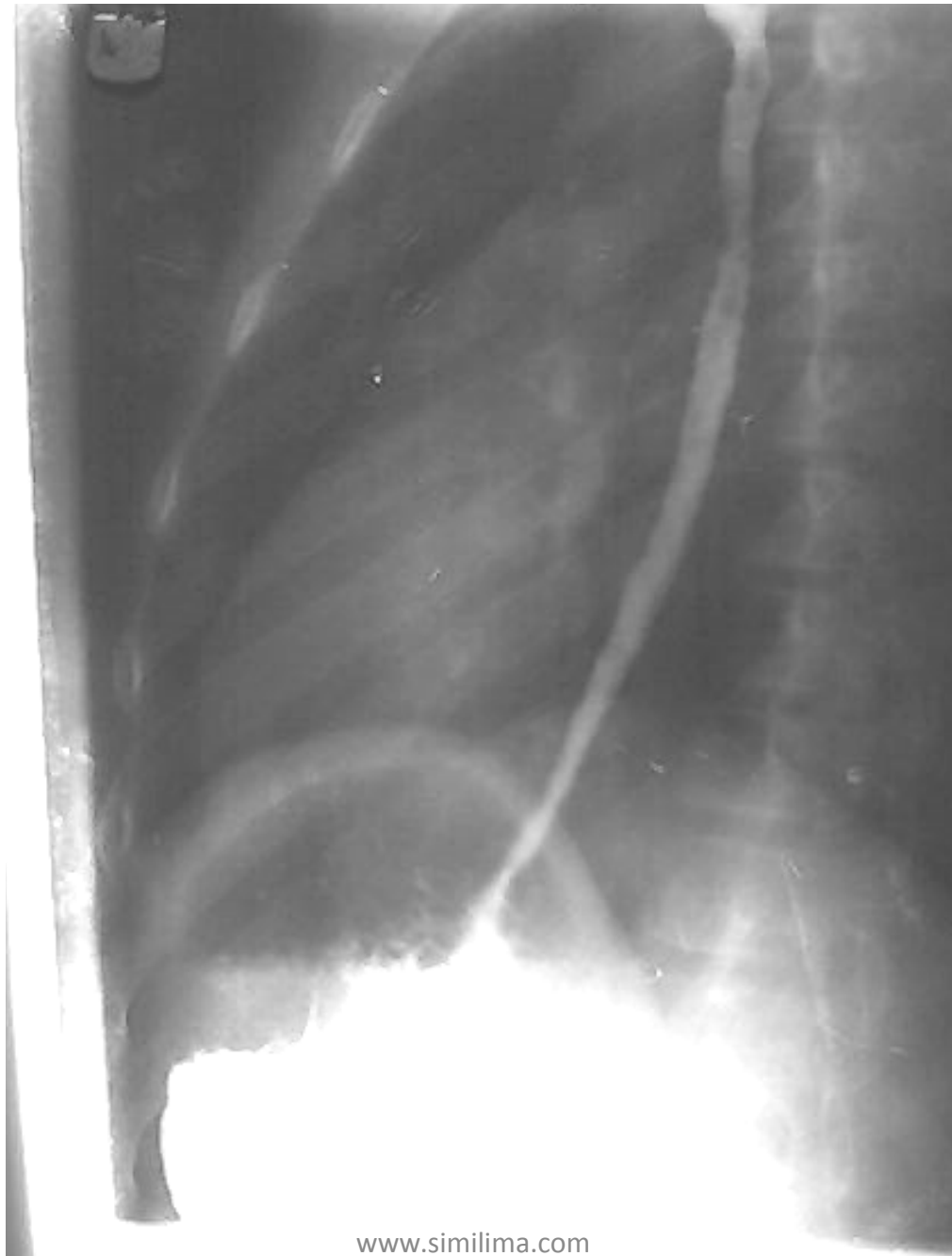

Ca oesophagus



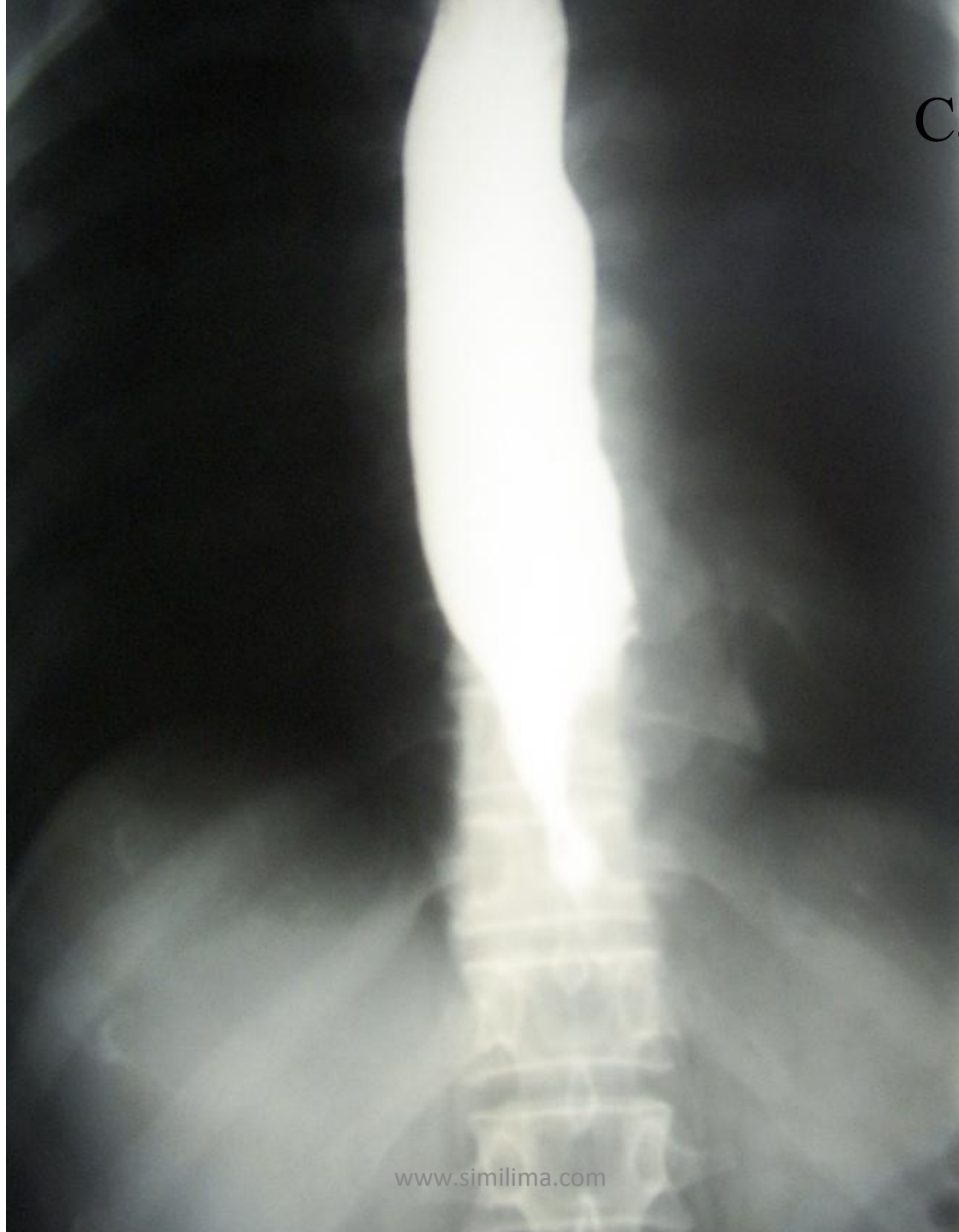

Corkscrew oesophagus









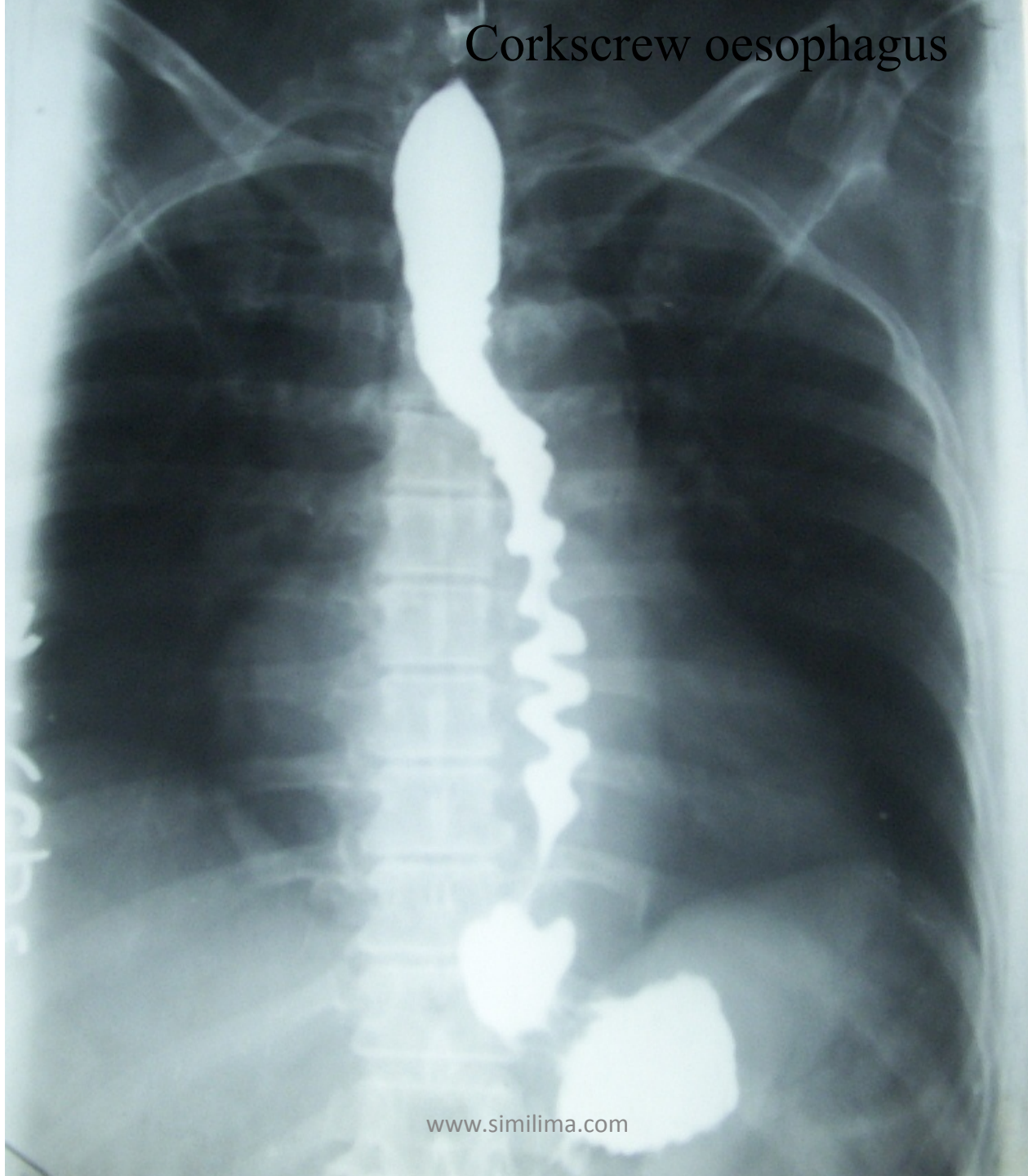

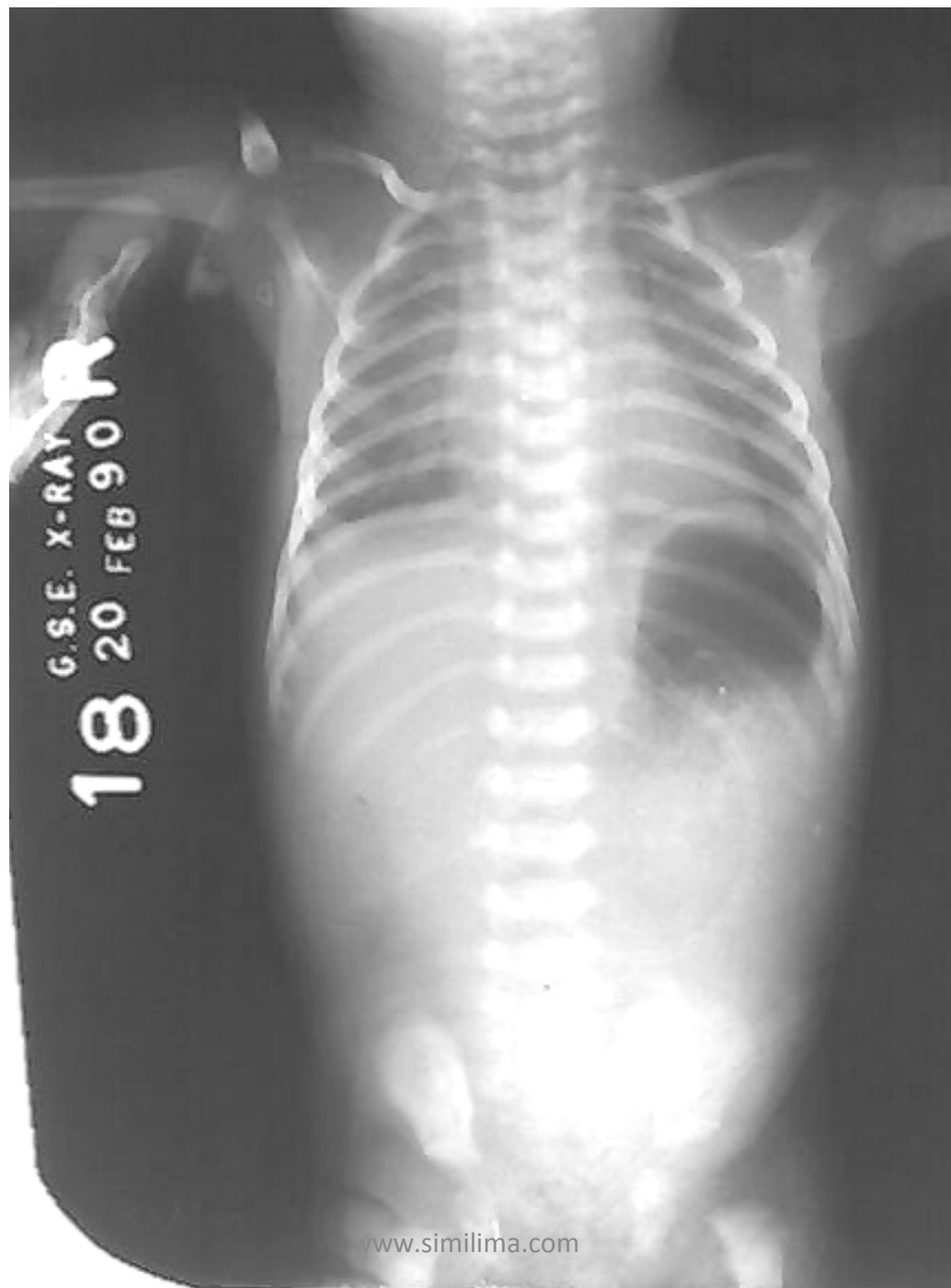

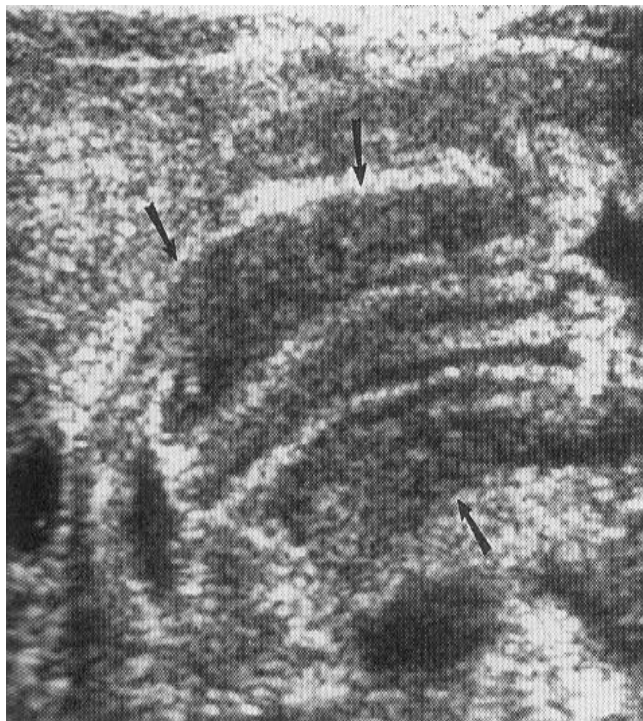

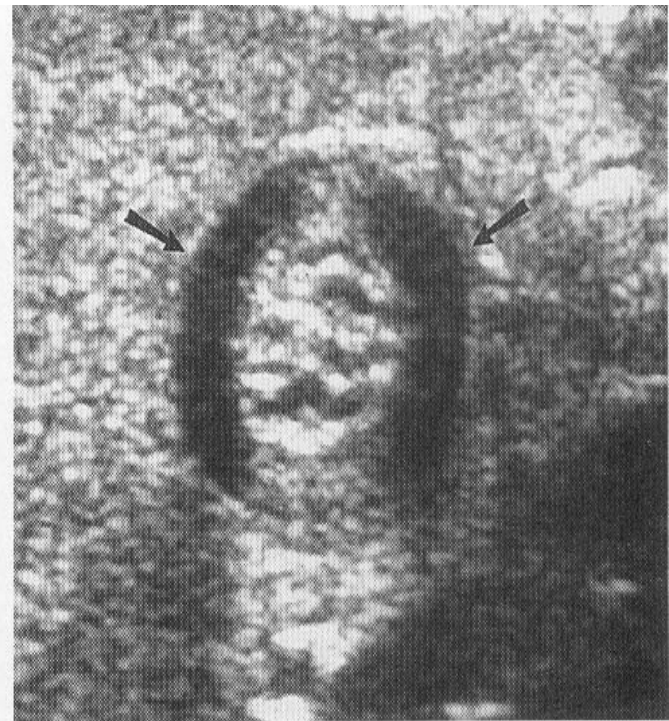

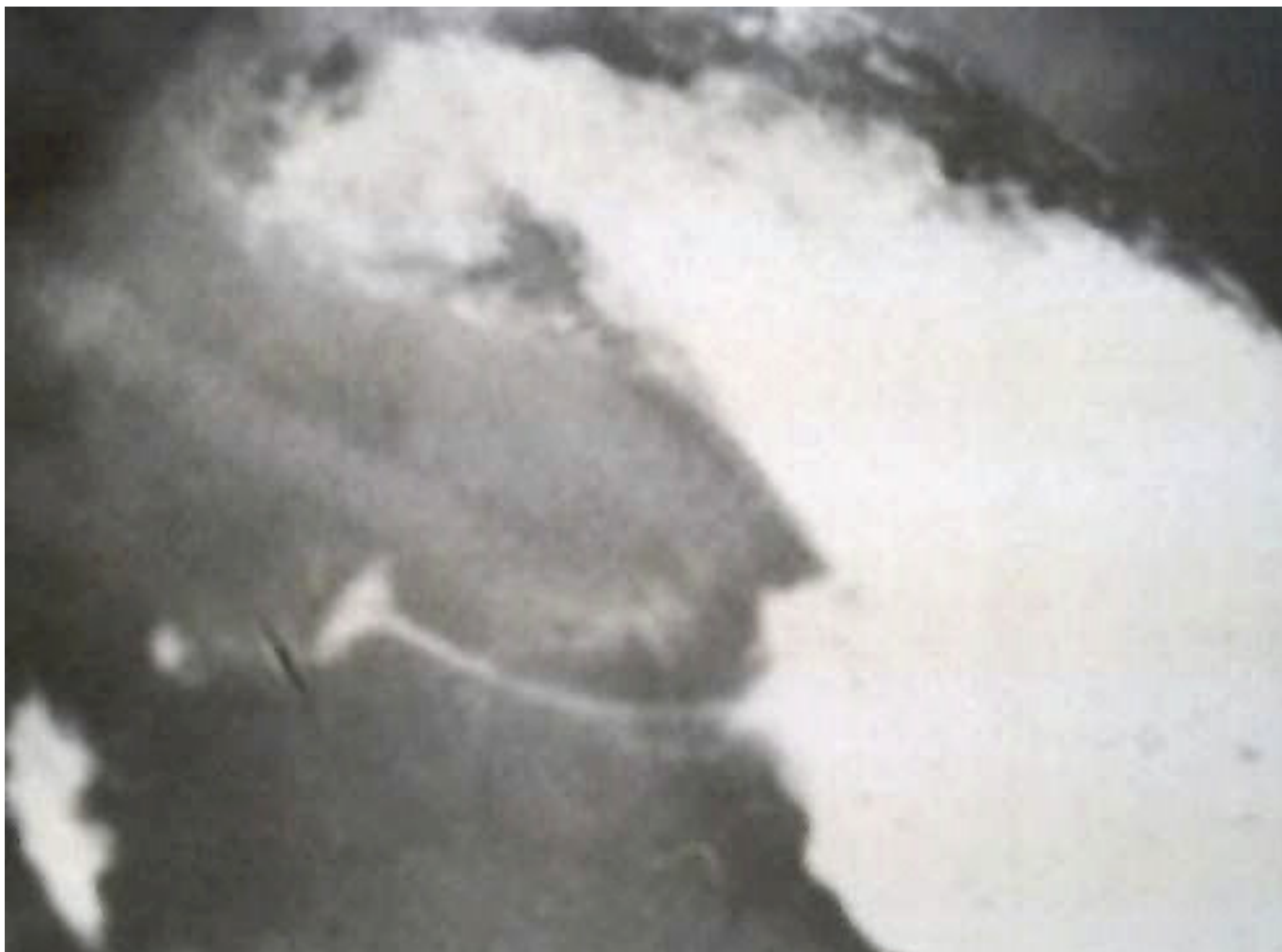

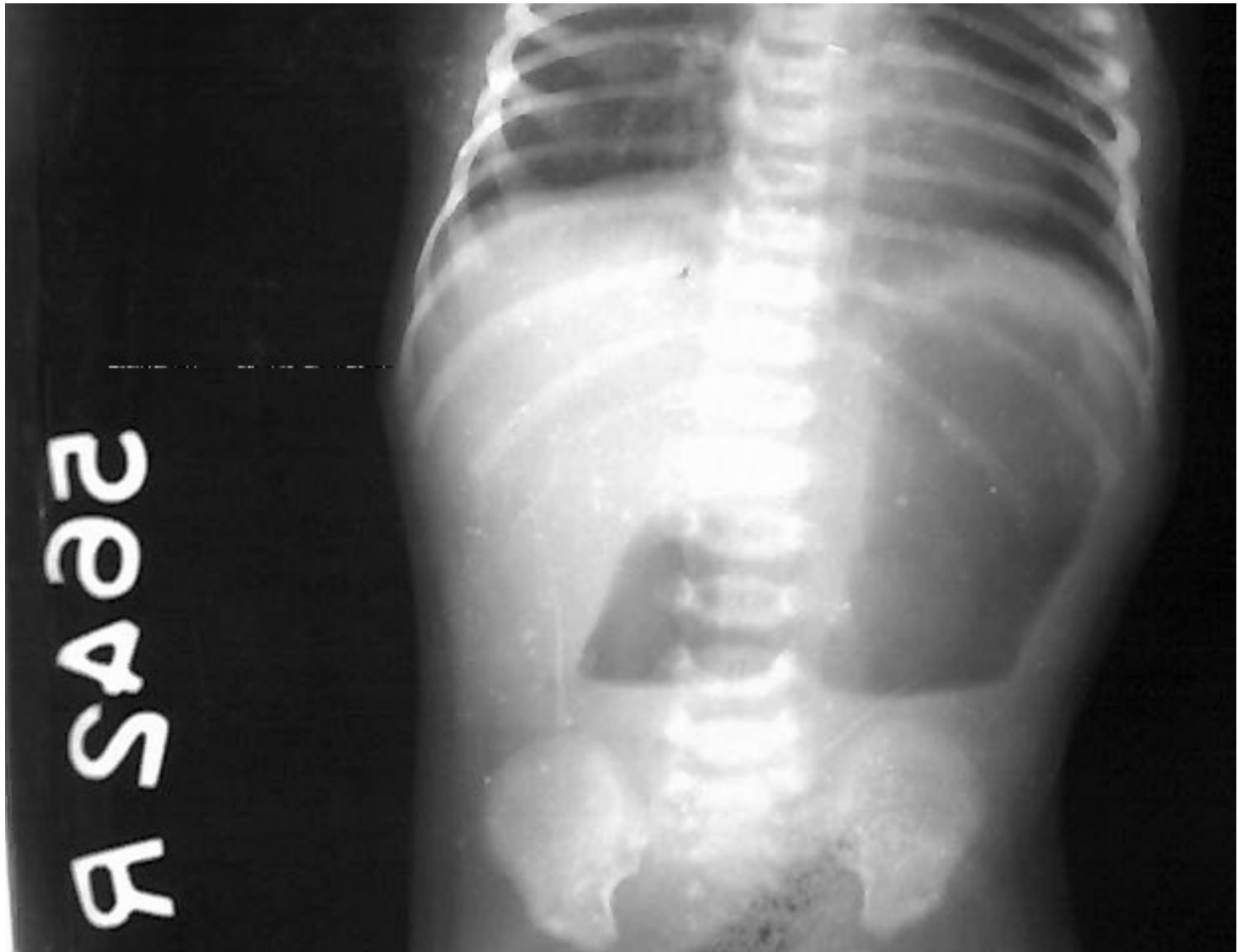

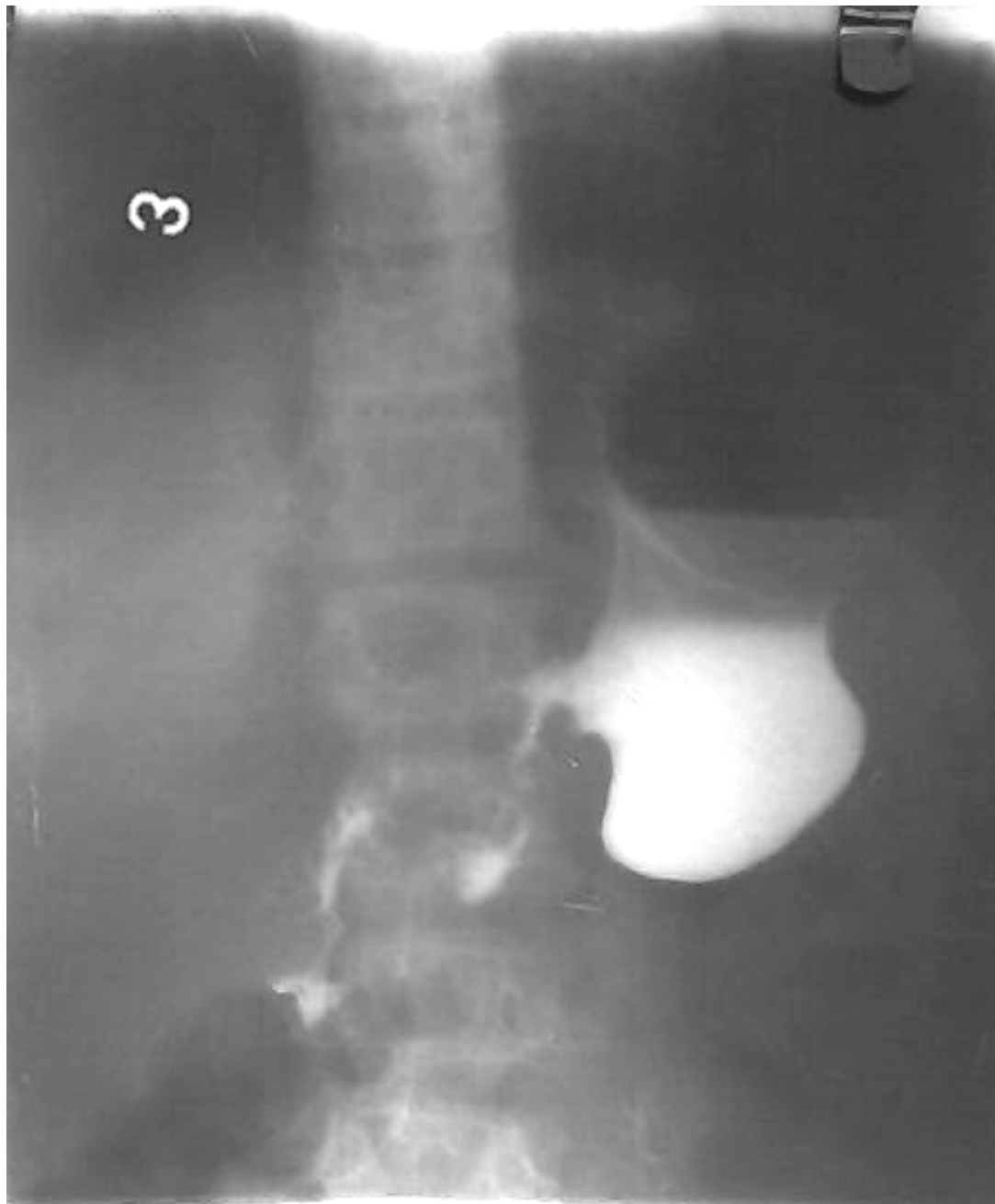

Linitis plastica

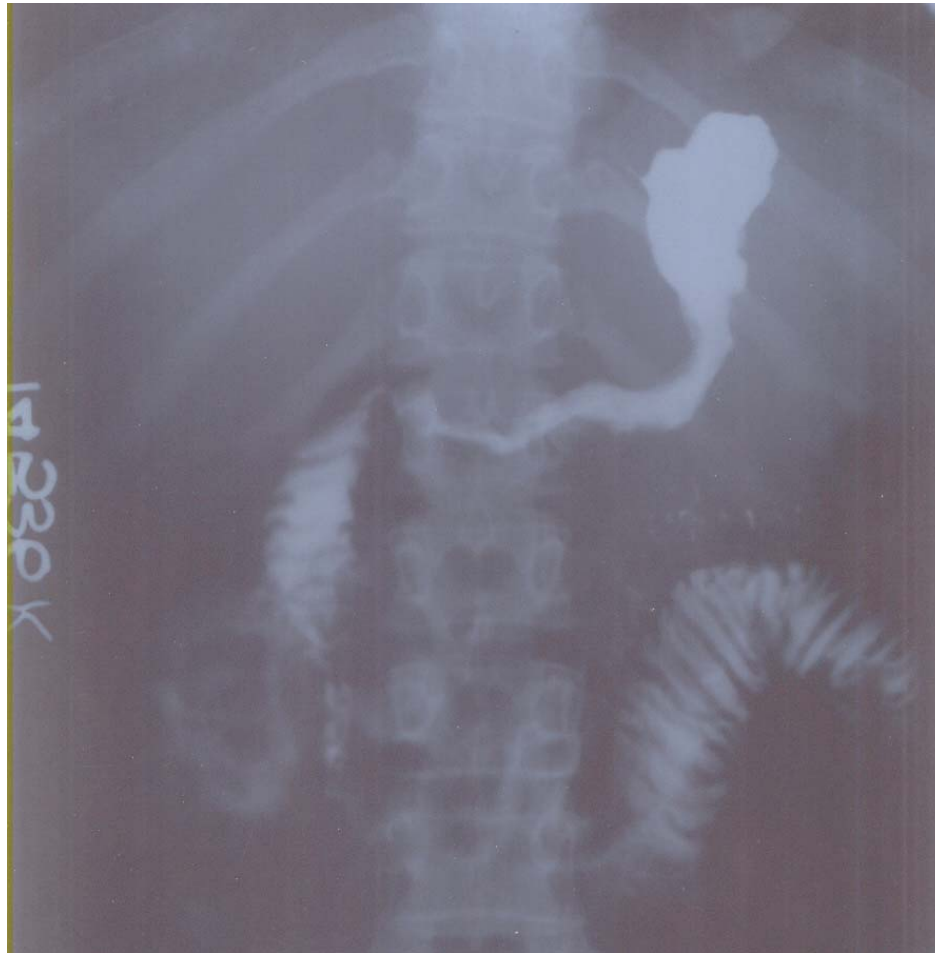

Gastric ulcer





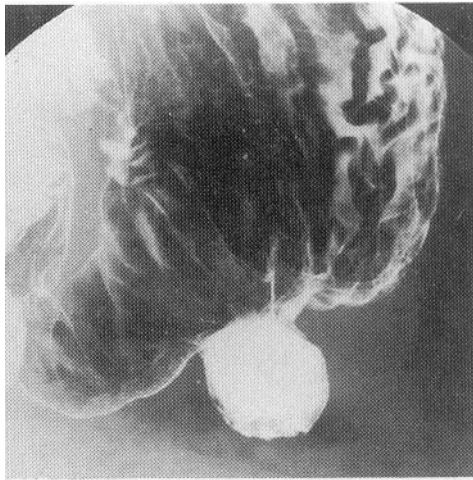

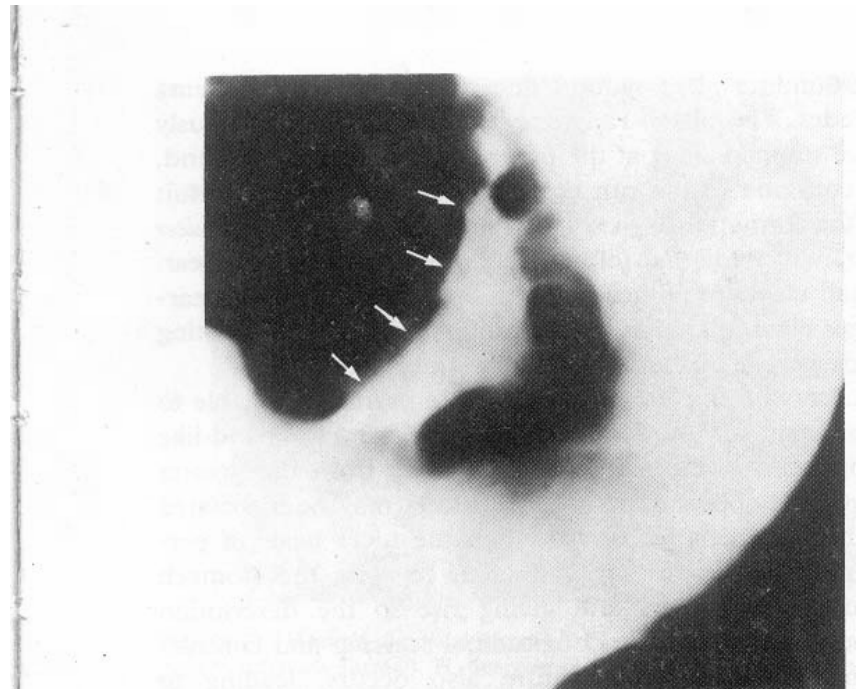

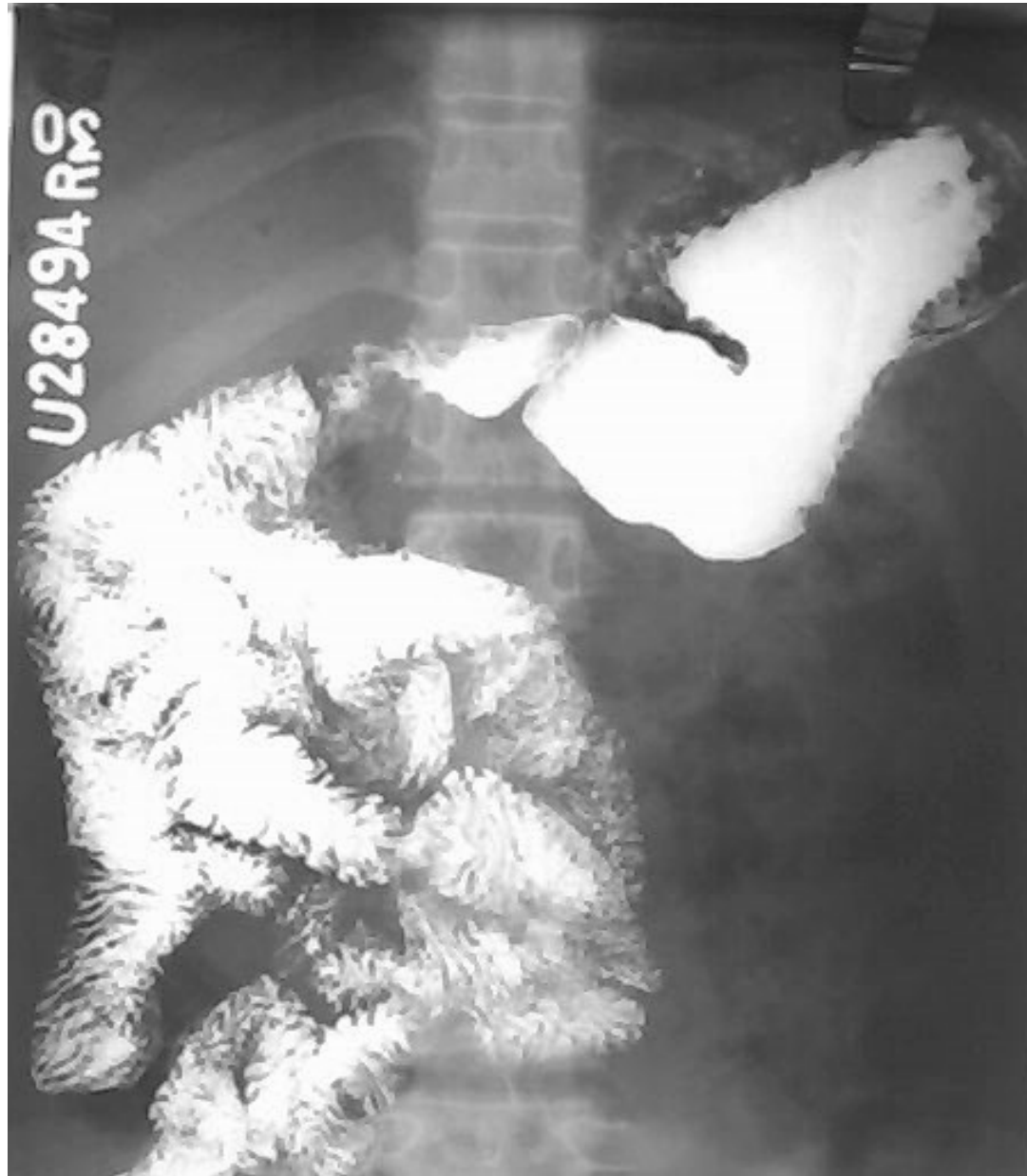

Enteroclysis





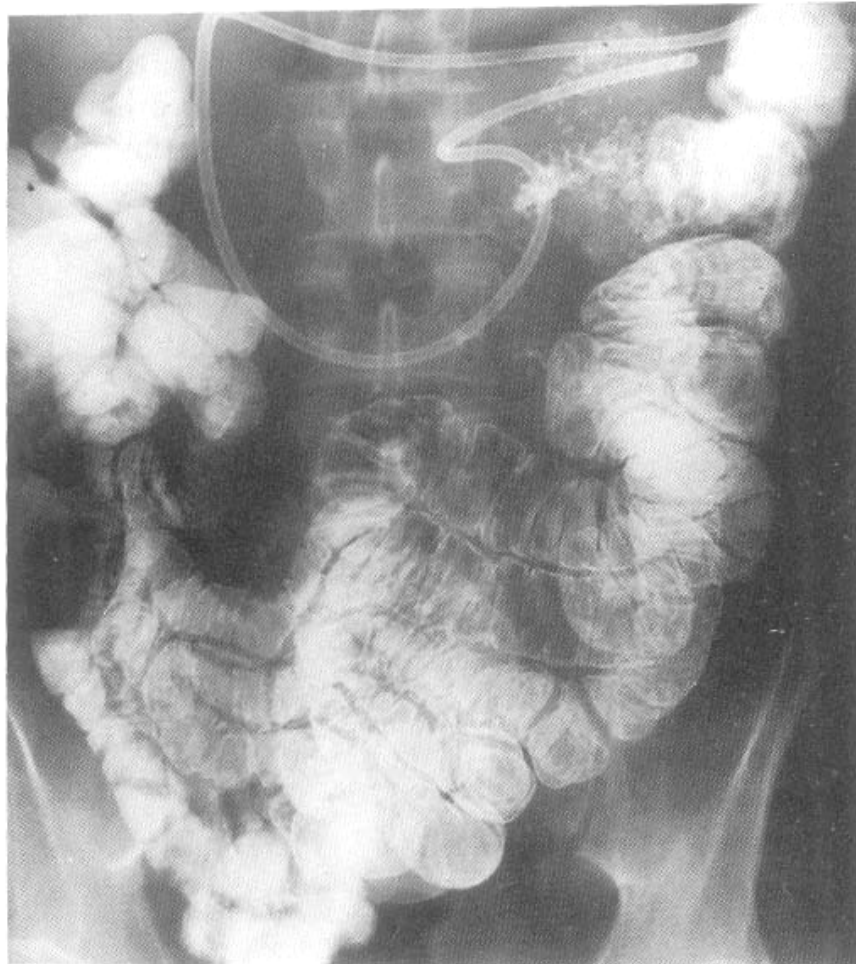

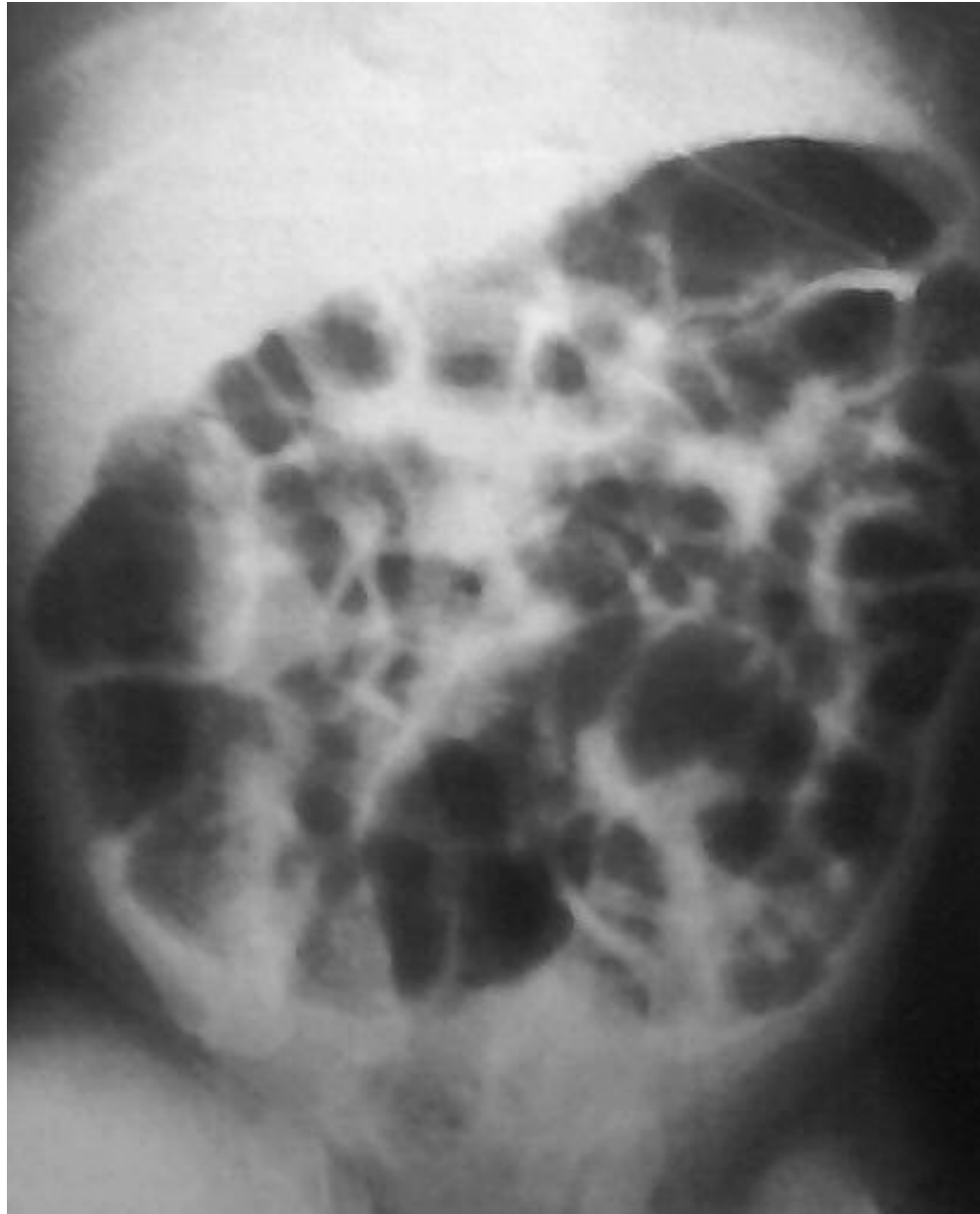

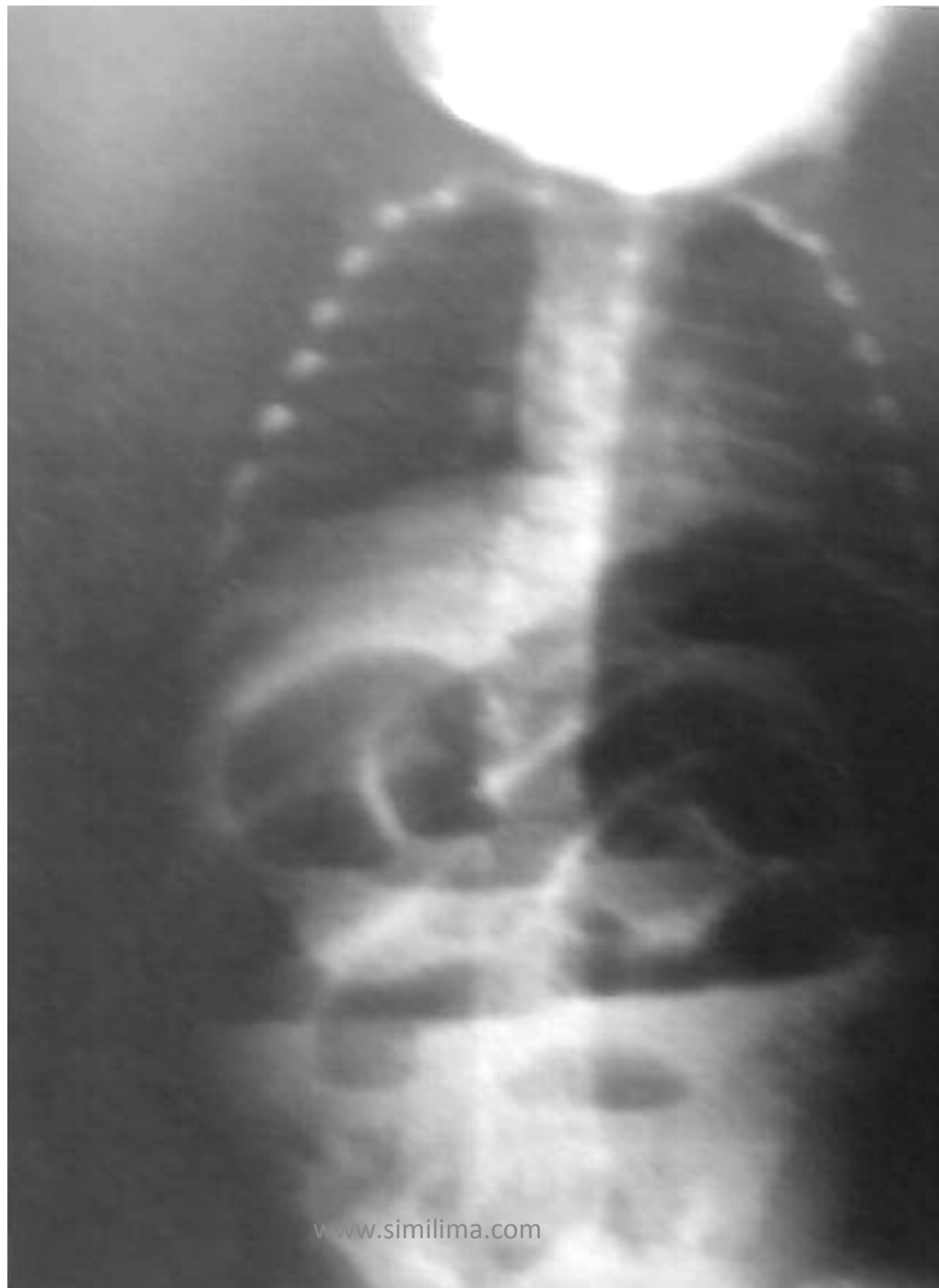

String of bead sign





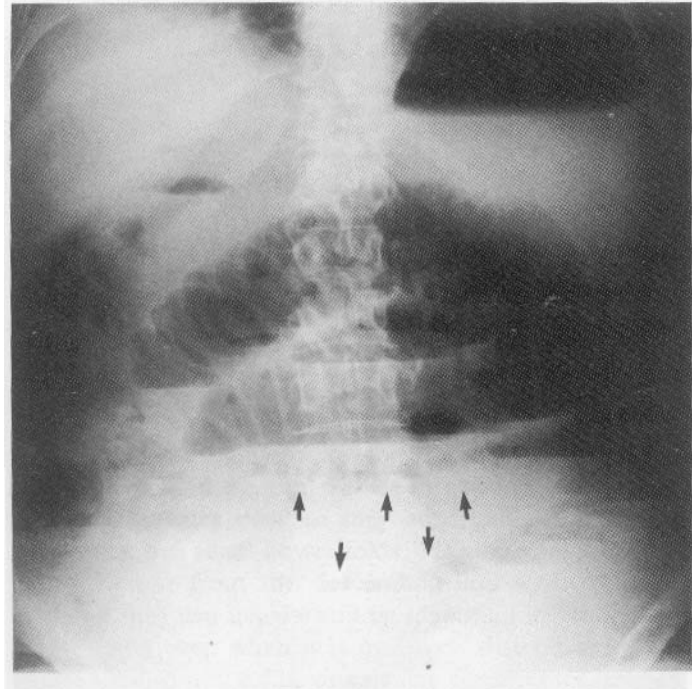

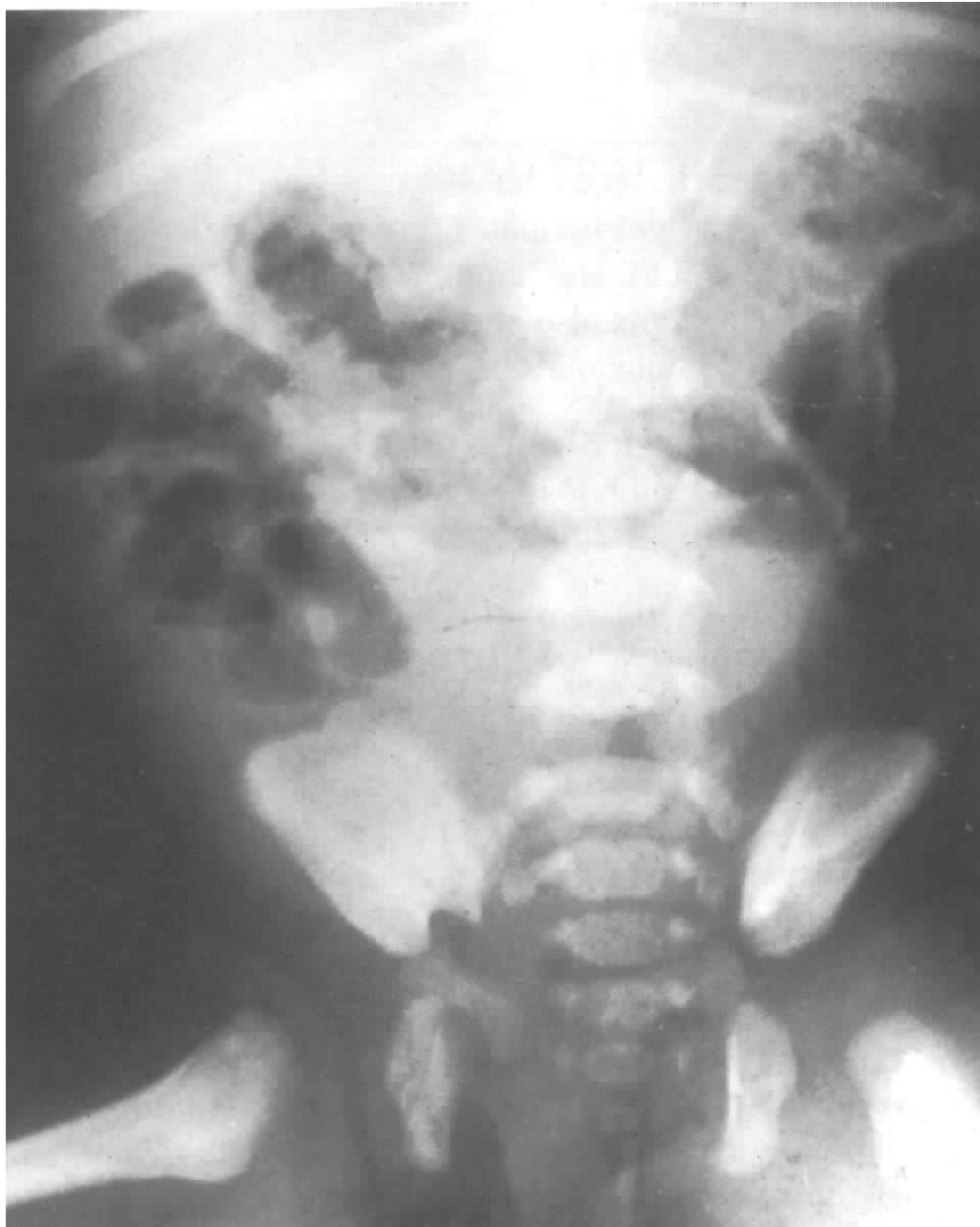

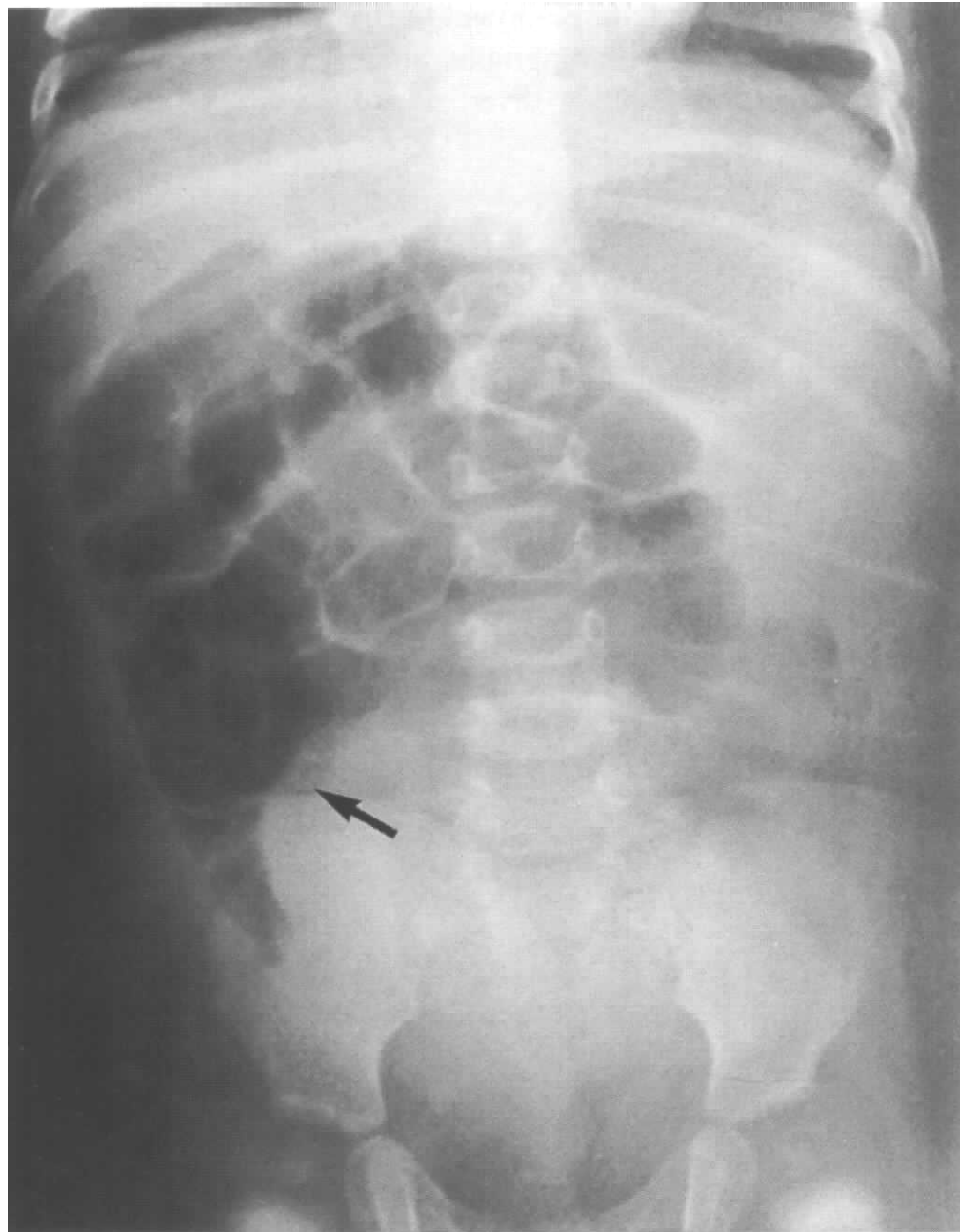

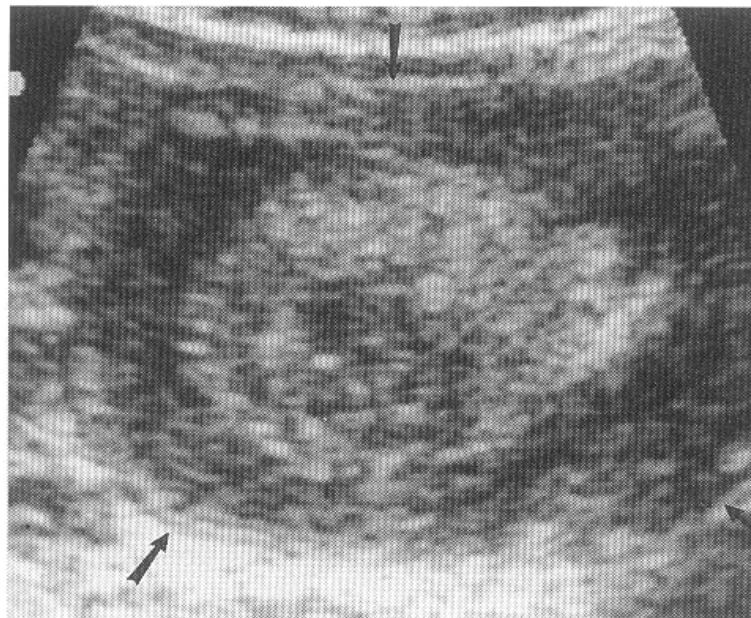

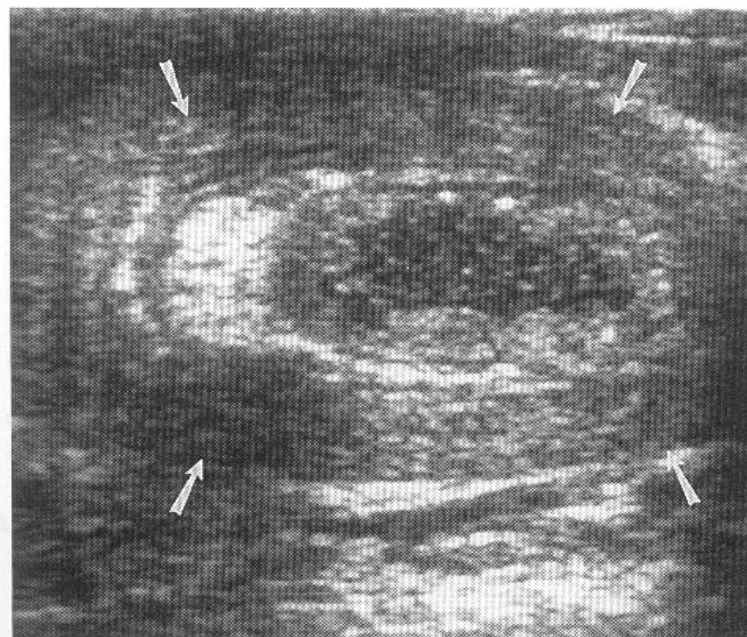

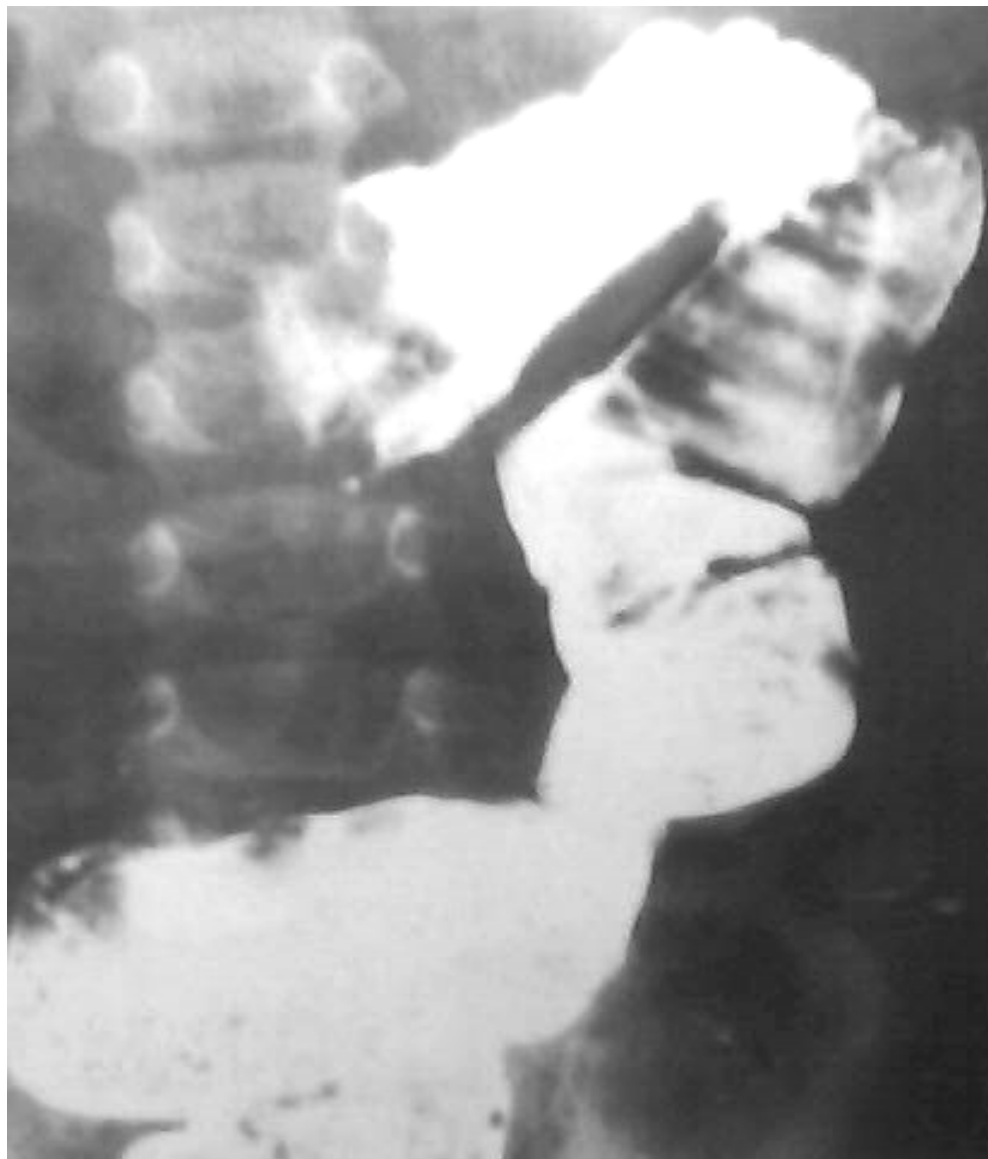

Ischemic colitis



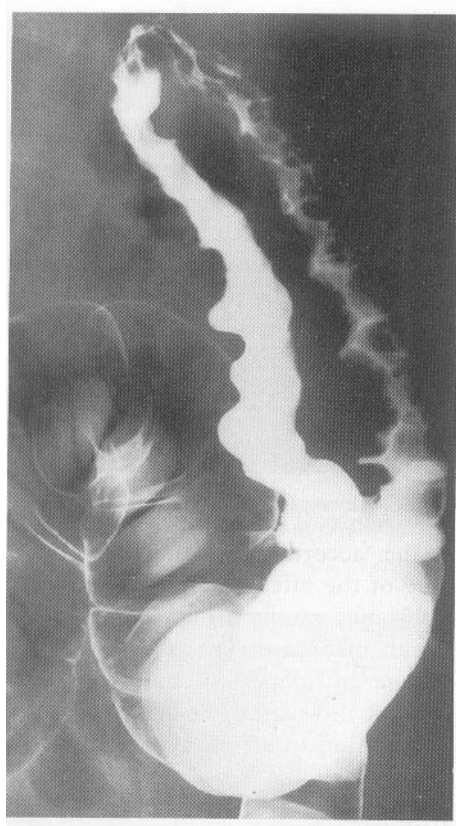

Ulcerative colitis

